Clinical case of alveolar ridge preservation with alloplastic material: Results at 6 months

Selene P. Navarro Suárez. Odontologist. Master in dental surgery, Seville. Daniel Torres Lagares. Co-director, Master in dental surgery course, Seville. Jose Luis Gutiérrez Pérez. Co-director, Master in dental surgery course, Seville.

Introduction

The aim of this study is to demonstrate the results of treatment with dental implants placed after using bone filling biomaterial: beta-tricalcium phosphate (RTR bone grafting material - Septodont).

As is known, when the absence of a tooth is to be restored through a dental implant after extraction, even though the implant is not placed immediately for a reason, e.g. infection in the dental alveolus, the alveolus is preserved to minimize bone resorption as far as possible. The postextraction resorption or bone loss mainly occurs in the vestibular wall. The measurements were made at 1.24 mm (vertical) and 3.79 mm (horizontal).¹ Some authors estimate that 50% of the resportion volume occurs in the 12 months following the extraction and that two-thirds of this volume are lost in the first three months.² The need to maintain hard and soft tissue means that it is crucial to avoid or minimize the bone resorption caused by the loss of a tooth.

Current studies indicate that, using the socket preservation technique, it is possible to reduce this loss of volume by around 1 mm vertically and around 3 mm horizontally.3 In the case shown here, the patient presented an infected alveolus due to failed endodontic treatment and irreparable fracture. Given the risk involved in placing an implant in these conditions, it was decided to carry out the procedure in a second session. In these cases, the preservation of the alveolus is highly recommended to avoid bone resorption as far as possible. From among the techniques available, we opted for filling with biomaterial of choice. The different steps taken are documented in a previous article. Once the regeneration period was over, we took a 3D image of the dental arch to plan the placement of the implant, which we describe below.

Clinical Case

The implants were placed six to nine months after the regenerative surgery following a surgical protocol similar to the one previously indicated for the extraction. The 53-yearold female patient was anaesthetized in the area, a crestal incision made (Fig. 1-4) with mucoperiosteal flap [total thickness] procedure without any vertical incisions. We visualised the appearance of the regenerated bone (Fig. 5) in line with the 3D image (Fig. 1-3) previously made and studied. We placed the two implants (Figs. 6-8) in accordance with the manufacturer's milling protocol (Straumann[®]). Finally, the flap was adapted by suturing and a post-operative image was taken (Fig .9-10). The patient was advised to rinse with 0.5 chlorhexidine three times a day for 10 days, starting from the second day. As medical treatment, 1 g of amoxicilin every 8 hours for 7 days and 600 mg of Ibuprofen every 8 hours for days. The stitches were removed after 10 days. The patient was checked over three months, and the re-entry and placement of the healing abutments carried out to create the soft tissue and begin the prosthetic procedure.

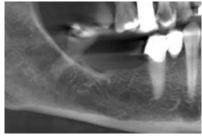

Fig. 1: Control Preoperative radiography of alveolar preservation.

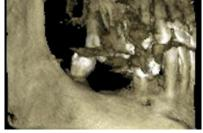

Fig. 3: 3D reconstruction where the height of the preserved ridge is seen.

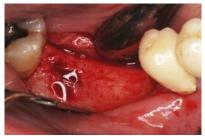

Fig. 5: Image showing the height and width of the preserved alveolar ridge.

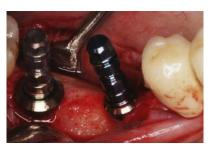

Fig. 7: Image of implant placement process II.

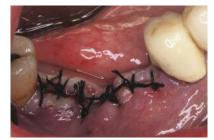

Fig. 9: Immediate postoperative image where the suture is observed.

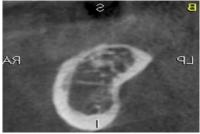

Fig. 2: 3D study cut.

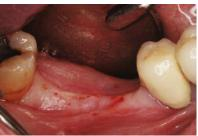

Fig. 4: Preoperative intraoral view of the quadrant to be intervened.

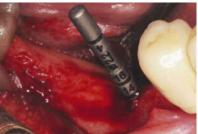

Fig. 6: Image of implant placement process I.

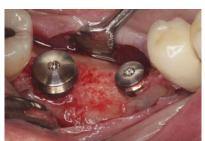

Fig. 8: Placement of the two implants in an ideal position.

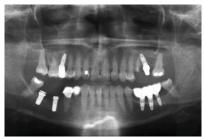

Fig. 10: Immediate postoperative ortopantomography radiography.

Discussion

The dimensional changes in the alveolar ridge following a tooth extraction considerably compromise the functional and aesthetic results of restorations made in partially edentulous areas.

The restoration of isolated alveoloar defects using implants, as is the case here, shows that bone regeneration through the use of betatricalcium phosphate is an option to be considered, both from the clinical point of view and from the patient's perspective.

Following a healing period of between 6-9 months it was possible to place the implants without the need for any other regeneration procedure.⁴⁻⁷

Conclusion

The case presented indicates that beta-tricalcium phosphate (RTR bone grafting material -Septodont) can be used successfully for bone regeneration in dental implant treatment.

One of the main advantages of this technique is the elimination of the inevitable morbidity and problems associated with autologous bone graft, both in the intraoral and the extraoral areas.⁸⁻¹¹

The patient's opinion on the treatment was very positive, both on the process itself and on the appearance achieved, and on the functioning observed after 12 months of monitoring.



Authors: Selene P. Navarro Suárez Dentist, University of Seville. Master Oral Surgery, University of Seville. Assistant Professor of the Master of Oral Surgery, University of Seville. Member of the Spanish Society of Oral Surgery (SECIB) Private practice limited to oral surgery.

Daniel Torres Lagares Co-director, Master in dental surgery course, Seville.

Jose Luis Gutiérrez Pérez Co-director, Master in dental surgery course, Seville.

References

- 01. Tan WL, Wong TL, Wong MC, Lang NP. A systematic review of post-extractional alveolar hard and soft tissue dimensional changes in humans. Clin Oral Implants Res. 2012 Feb;23 Suppl 5:1-21
- Schropp L, Wenzel A, Kostopoulos L, Karring T. Bone healing and soft tissue contour changes following single-tooth extraction: a clinical and radiographic 12-month prospective study. Int J Periodontics Restorative Dent. 2003 Aug;23(4):313-23.
- 03. Orgeas et al. Surgical Techniques for Alveolar Socket Preservation: A systematic Review. Int. J. Oral Maxillofac. Implants. 2013; 28: 1049-1061.
- 04. Nkenke E, Schulze-Mosgau S,Radespiel M. Morbidity of harvesting of chin grafts: A prospective study. 2001. Clin Oral Implant Res 12:495-502.
- 05. Silva FM, Cortez AL, Moreira RW, Mazzonetto R. Complications of intraoral donor site for bone grafting prior to implant placement. Implant Dentistry 2006. 15, 420-426
- 06. Nkenke E, Wcisbach V, Winckler E, Kessler P. Morbidity of harvesting of bone grafts for the iliac crest for preprosthetic procedures: A prospective study. Int J Oral Maxillofac Surg. 2004. 33:157-163.
- 07. Bagain ZH, Anabtawi M, Karaky AA, Malkawi Z. Morbidity from anterior iliac crest bone harvesting for secondary alveolar ridge augmentation: an outcome assessment study. Journal of Oral & Maxillofacial Surgery. 2009. 67, 570- 575.
- Antoun H, Sitbon JM, Martinez H, Missika P. A prospective randomized study comparing two techniques of bone augmentation: inlay graft alone or associated with membrane. Clinical Oral Implants Research. 2001. 12, 632-639.
- 09. FriedmannA, Strietzel FP, Maretzki B, Pitaru S, Bernimoulin JP. Histological assessment of augmented jaw bone utilizing a new collagen membrane compared to standard barrier membrane to protect a granular bone substitute material. Clinical Oral Implants Research 2002. 13, 587-594.
- 10. Valentini P, Abensur DJ. Maxillary sinus grafting with an organic bovine bone: a clinical report of long-term results. Int J Oral Maxillofac Implants. 2003;18:556-60.
- 11. Wallace SS, Froum SJ, Cho SC, Elian N, Monteiro D, Kim BS, Tarnow DP. Sinus augmentation utilizing anorganic bovine bone (Bio-oss) with absorbable and nonabsorbable membranes placed over the lateral window: histomorphometric and clinical analysis. International Journal of Periodontics and Restorative Dentistry.2005. 25, 844-852.